



Anatomical and Histological Study of the Female Reproductive System (*Columba oenas*) during the Egg-laying Period

Sura Abdul Munaff Abdul Wahab¹

10.18805/ajdfr.DRF-578

ABSTRACT

Background: In this study, the female reproductive system of *Columba oenas* was examined during the egg laying stage, focusing on its general structure and microscopic characteristics.

Methods: Obsessive monitoring operations were performed, as well as different parts of the egg canal, which include infundibulum, magnum, isthmus, uterus and vagina.

Result: These parts showed clear anatomical differences, each with special textile features that seem to play distinctive roles related to the growth and movement of eggs. In magnum it was found that the bulk contains clear mucous folds and many secretory glands. The isthmus had a star-shaped lumen and was lined with a false cylindrical epithelium. In the uterus, branching tube glands, rich in multiple mucous sugars are observed, which are likely to contribute to the process of cortex formation. The vaginal area showed longitudinal folds consisting of cylindrical epithelial fabric. These changes combined indicate that the reproductive system adapts structurally while laying eggs to support the needs and laying eggs.

Key words: Al-aseel dove, Anatomy, *Columba stock dove*, Egg channel, Egg laying, Tissue science.

INTRODUCTION

Birds represent a significant group of vertebrates that have garnered considerable attention from researchers due to their distinctive centralized morphological and physiological traits (Williams, 2012; Yaseen *et al.*, 2025; M Obaid *et al.*, 2025). Understanding the avian reproductive system is crucial for advancing knowledge of reproductive biology and improving productivity in certain domesticated bird species (Johnson, 2014; Yaseen *et al.*, 2024; Obaid *et al.*, 2020).

The common wood or stock pigeon (*Columba oenas*), belonging to the family Columbidae (pigeons and doves), is identifiable by its blue-grey plumage marked with black wing spots. Males typically measure 32-34 cm in body length and weigh between 303-365 g, while females weigh approximately 286-290 g (BirdLife DataZone, 2023). In Iraq, the species is prevalent in the northern and central regions, favoring habitats such as open woodlands, farmlands with scattered trees and hedgerows (Al-Mansour and Al-Zghoul, 2020).

The female avian reproductive system differs notably from that of most mammals. While mammals typically possess paired ovaries and uterine horns, female birds develop only a single functional ovary and oviduct (left side), as the right ovary and oviduct regress during embryonic development (Onagbesan *et al.*, 2009; Obaid *et al.*, 2020; Kareem *et al.*, 2023). The avian oviduct comprises five distinct regions: infundibulum, magnum, isthmus, uterus and vagina. Each of these parts performs specialized functions during the activity of the oviduct, including the processes from reception of the egg to its laying (Sasanami *et al.*, 2013; Altemeemi *et al.*, 2021; Al-Khuzayy *et al.*, 2024). The anatomical and histological characteristics of the female reproductive system in birds are influenced by

¹Department of Biology, College of Science, University of Baghdad, Baghdad, Iraq.

Corresponding Author: Sura Abdul Munaff Abdul Wahab, Department of Biology, College of Science, University of Baghdad, Baghdad, Iraq. Email: sura.munaf@sc.uobaghdad.edu.iq

How to cite this article: Wahab, S.A.M.A. (2025). Anatomical and Histological Study of the Female Reproductive System (*Columba oenas*) during the Egg-laying Period. *Asian Journal of Dairy and Food Research*. 1-11. doi: 10.18805/ajdfr.DRF-578.

Submitted: 24-07-2025 **Accepted:** 14-10-2025 **Online:** 21-11-2025

physiological conditions and vary with the breeding season (van der Klein *et al.*, 2020). During the egg-laying phase, the ovary and the oviduct undergo a major structural remodeling driven by hormonal fluctuations associated with ovulation (Hrabia *et al.*, 2021). Similar physiological adaptations have been observed in other bird species, such as ducks and emu (Kim *et al.*, 2016; Vijayakumar *et al.*, 2016). Furthermore, inter-species textural differences, including Turkey and ostrich, have been documented, especially in infundibulum, magnum isthmus and uterus (Yahya *et al.*, 2024; Hameed *et al.*, 2025). However, detailed anatomical and tissue information on the *Columba oenas* oviduct during the egg-laying period is still limited compared to other pigeon species previously studied. This study aimed to investigate that of the gross and microscopic female reproductive system in Stock Doves (*Columba oenas*) during the egg-laying phase. Focus was placed on the ovary and individual oviduct segments to identify morphological and histological features associated with functional specialization for egg formation in this species.

MATERIALS AND METHODS

Samples

This study utilized fifteen (15) adult female Stock Doves (*Columba oenas*) during the egg-laying period (March to May), with an average body weight range of 270-285 g. Birds were obtained from local markets and maintained under standard management conditions: Temperature (22-25°C), photoperiod (14 h light:10 h dark) and appropriate nutrition. The birds were confirmed to be in the laying phase through reproductive behavior observation and post-mortem examination of the reproductive system. The study adhered to institutional ethical standards for laboratory animal care and use.

Anatomical study

Birds were anesthetized using chloroform and humanely euthanized. After opening the abdominal cavity, the entire female reproductive system (ovary and oviduct) was carefully excised. Gross anatomical observations were recorded and photographed. Morphometric measurements were taken using a calibrated ruler and digital calipers, recording: Length of each oviduct segment (mm), Weight of each segment (g), Diameter of each segment (mm), Number of mucosal folds per segment and Height and width of mucosal folds (μm).



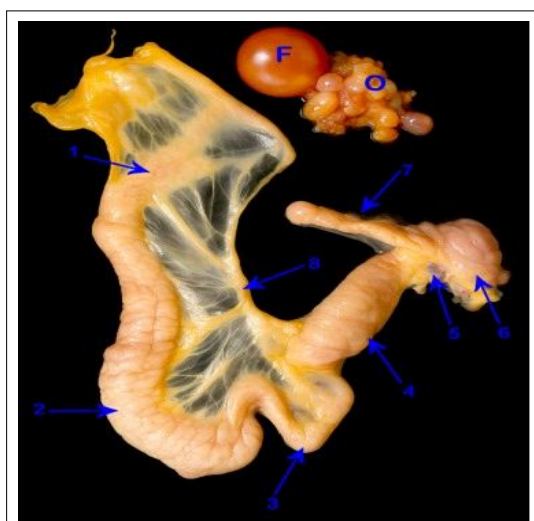

(F): large preovulatory follicles with smooth, glistening surfaces, indicating imminent vulation; (O): Ovary containing follicles at various stages of development; (1) Infundibulum; (2) Magnum: The longest and thickest part of the oviduct; (3) Isthmus; (4) Uterus (shell gland); (5) Vagina: A short terminal segment aiding in egg passage into the cloaca; (6) Cloaca; (7) Reduced right oviduct: A rudimentary and nonfunctional oviduct remnant; (8) Dorsal mesentery of the oviduct.

Fig 1: Genital apparatus of a laying *Columba oenas* (gastrointestinal tract removed) This image shows the left reproductive system of an adult laying *Columba oenas* female with the gastrointestinal tract removed for anatomical clarity.

Histological study

Small samples (0.5 cm) were collected from the ovary and each oviduct segment (infundibulum, magnum, isthmus, uterus, vagina). Samples were fixed in 10% neutral buffered formalin for 48 hours, washed in running water, dehydrated through graded ethanol series (70%, 80%, 90%, 95%, 100%), cleared in xylene, embedded in paraffin wax and sectioned at 5 μm thickness using a rotary microtome. For general histology, the sections were stained with: Hematoxylin and Eosin, for neutral carbohydrates stained by periodic acid-schiff (PAS) and alcian blue (AB) for acidic carbohydrates.

Histomorphometry analysis

light microscope with an attached digital camera used for Sections examination. The following measurements were made using ImageJ software: Epithelial thickness (μm), mucosal fold height (μm), Mucosal fold width (μm), submucosal layer thickness (μm) and muscular layer thickness (μm).

Statistical analysis

Statistical analysis was performed by SPSS 25. For all data, means and standard deviations were obtained. Comparison between the various segments of the oviduct was performed by one-way ANOVA followed by Tukey's test for multiple comparisons. $P < 0.05$ was statistically significant.

RESULTS AND DISCUSSION

Gross anatomy of the female reproductive system

Gross examination revealed a functional left ovary and left oviduct, with the right ovary and oviduct being vestigial (Fig 1). The left ovary was located dorsally in the abdominal cavity anterior to the left kidney, appearing cluster-like with ovarian follicles at various developmental stages, ranging from small primary follicles to large mature yellow follicles.

The oviduct consisted of five anatomically distinct segments from anterior to posterior: Infundibulum, Magnum, Isthmus, Uterus and Vagina (Fig 1). The infundibulum formed a funnel receiving the ovulated ovum; the magnum was the longest segment; the isthmus had a relatively smaller diameter; the uterus was the most dilated; and the short vagina opened into the cloaca.

The gross morphometric measurements of the different segments of the oviduct (Table 1). The results showed significant differences ($P < 0.05$) in the measurements among the various segments. The magnum was the longest segment, with an average length of 41.24 ± 0.55 mm, while the infundibulum was the shortest, with an average length of 22.43 ± 0.72 mm. The uterus was the heaviest segment, weighing 455.8 ± 0.83 g, whereas the infundibulum was the lightest at 67.8 ± 0.79 g. Regarding diameter, the magnum had the largest average diameter at 425.43 ± 0.35 mm, while the infundibulum had the smallest at 50.63 ± 0.48 mm.

Histology of the ovary

Histologically the ovary is composed of an outer cortex and an inner medulla that is vascular (Fig 2A). The cortex contained follicles at various stages: Primary follicles with a single layer of granulosa cells and secondary follicles with multilayered granulosa cells (Fig 2B). Mature follicles exhibited a single layer of granulosa cells, a vascular theca interna and a fibrous theca externa (Fig 2C). The medulla contained blood vessels, connective tissue and nerves (Fig 2D).

Histology of the oviduct

Infundibulum

The infundibular wall comprised of four layers: Tunica mucosa, T. submucosa, T. muscularis and T. serosa (Fig 3A). The mucosa featured finger-like folds (Fig 3B) lined by simple columnar epithelium with ciliated and non-ciliated cells (Fig 3C). The lamina propria had scattered lymphoid

nodules and mucous glands (Fig 3D). The muscularis was relatively thin, with inner circular and outer longitudinal layers.

Table 2 presents the histological measurements of the oviduct. The mean epithelial thickness of the infundibulum was $18.45 \pm 0.33 \mu\text{m}$, the submucosal thickness was $28.71 \pm 0.47 \mu\text{m}$ and the muscular layer thickness was $65.38 \pm 0.56 \mu\text{m}$. The mean height of the mucosal folds was $310.25 \pm 0.82 \mu\text{m}$ and their width was $82.46 \pm 0.63 \mu\text{m}$.

Magnum

The magnum wall showed four distinct layers (Fig 4A). The mucosa exhibited long, broad, leaf-like folds (Fig 4B). The lamina propria contained numerous PAS-positive secretory glands (Fig 4C). The surface epithelium was tall columnar with ciliated and non-ciliated cells (Fig 4D). The muscularis was thicker than in the infundibulum.

According to the histological measurements (Table 2), the mean epithelial thickness of the magnum was

Table 1: Gross morphometric measurements of oviduct segments in *Columba oenas* during egg-laying.

Part of oviduct	Length (cm) M $\pm$ SE (Range)	Weight (gm) M $\pm$ SE (Range)	Diameter (mm) M $\pm$ SE (Range)
Infundibulum	1.54 ± 0.10^a (1.4-2.3)	0.52 ± 0.05^a (0.47-0.57)	6.23 ± 0.23^a (5.8-6.7)
Magnum	9.88 ± 0.71^b (7.6-10.3)	1.69 ± 0.10^b (1.54-1.79)	11.73 ± 0.21^b (11.3-12.1)
Isthmus	4.64 ± 0.21^c (4.4-5.3)	0.90 ± 0.03^c (0.77-0.93)	7.32 ± 0.14^c (7.0-7.6)
Uterus	2.7 ± 0.24^d (1.7-2.9)	1.83 ± 0.12^{bd} (1.71-1.95)	15.4 ± 0.24^d (15.0-15.8)
Vagina	1.54 ± 0.14^a (1.2-1.9)	0.86 ± 0.06^c (0.80-0.92)	11.29 ± 0.30^b (10.8-11.7)

Data are expressed as means $\pm$ SE with ranges in parentheses. Dissimilar superscript letters indicate significant differences at $P < 0.05$: (a) significantly different from the magnum value; (b) significantly different from the infundibulum value; (c) significantly different from the uterus value; (d) significantly different from the isthmus value; (e) significantly different from the vagina value.

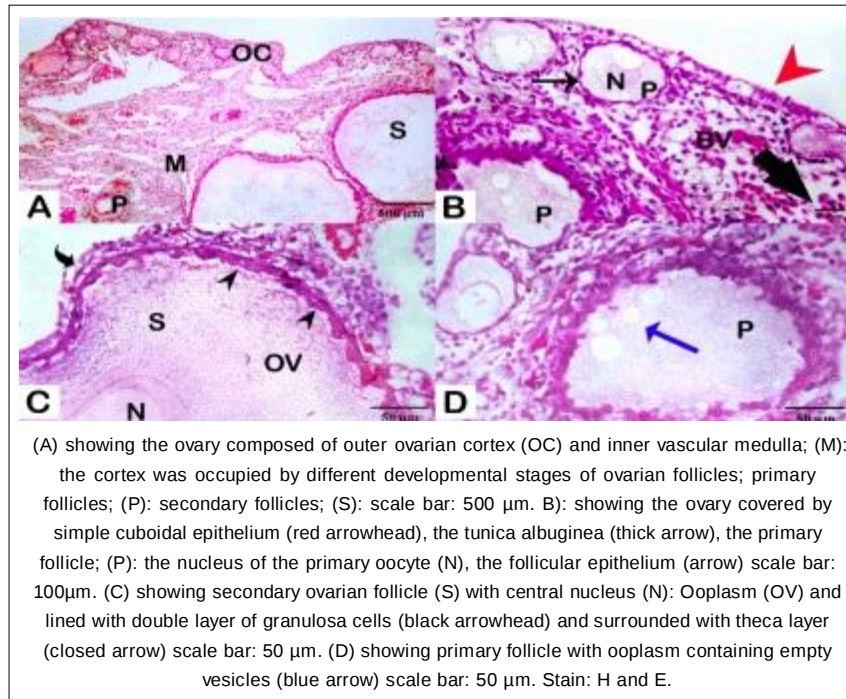

Fig 2: A photomicrograph of female *Columba oenas* ovary.

32.63±0.42 µm, which was significantly greater ($P<0.05$) than that of the infundibulum. The mean thickness of the submucosal layer was 175.34±0.75 µm and the muscular layer measured 125.82±0.68 µm. The mean height of the mucosal folds was 650.53±0.94 µm and their width was 195.76±0.85 µm, both of which were significantly greater ($P<0.05$) than those in the infundibulum.

Isthmus

The isthmus displayed a star-shaped lumen (Fig 5A), pseudostratified columnar epithelium (Fig 5B) and moderately PAS-positive secretory glands (Fig 5C). Blood vessels were observed in the submucosa (Fig 5D).

According to the histological measurements (Table 2), the mean epithelial thickness of the isthmus was 25.19±0.38 µm, the submucosal layer thickness was

90.54±0.63 µm and the muscular layer thickness was 130.47±0.72 µm. The mean height of the mucosal folds was 410.36±0.86 µm and their width was 120.83±0.74 µm.

Uterus

The uterine mucosa showed branched, complex folds (Fig 6A) and abundant branched tubular glands positive for PAS and AB (Fig 6B, C). The epithelium was ciliated (Fig 6D). The submucosa was highly vascularized.

According to the histological measurements (Table 2), the mean epithelial thickness of the uterus was 20.81±0.35 µm and the submucosal layer thickness was 250.65±0.82 µm, which was significantly the highest ($P<0.05$) among all oviduct segments. The muscular layer measured 180.37±0.77 µm. The mean height of the mucosal folds was 480.72±0.91 µm and their width was 170.58±0.81 µm.

Table 2: Histomorphometric measurements (µm) of oviduct segments in *Columba oenas* during egg-laying.

Part	Folds number (mm ²)	Folds height (µm)	Folds width (µm)	Epithelium height (µm)	Tunica submucosa thickness (µm)	Tunica muscularis thickness (µm)
Infundibulum	22.43±0.72 ^a	83.5±0.31 ^a	50.63±0.48 ^a	23.73±0.62 ^a	67.8±0.79 ^a	150.33±0.41 ^a
Magnum	41.24±0.55 ^b	205.7±0.77 ^b	425.43±0.35 ^b	33.18±0.54 ^b	235.3±0.39 ^b	74.21±0.27 ^b
Isthmus	37.64±0.33 ^c	325.8±0.47 ^c	85.37±0.69 ^c	78.25±0.44 ^c	225.9±0.68 ^b	530.16±0.52 ^c
Uterus	45.31±0.53 ^d	1760.4±0.41 ^d	360.77±0.75 ^d	40.42±0.30 ^d	420.5±0.59 ^c	535.73±0.58 ^c
Vagina	29.7±0.62 ^{bd}	465.3±0.29 ^e	180.9±0.40 ^e	27.63±0.56 ^{ab}	455.8±0.83 ^c	720.48±0.34 ^d

Data are expressed as means ± SD with dissimilar superscript letters (significantly differing at $P<0.05$): (a) significantly different from the vagina value; (b) significantly different from the uterus value; (c) significantly different from the isthmus value; (d) significantly different from the magnum value; (e) significantly different from the infundibulum value.

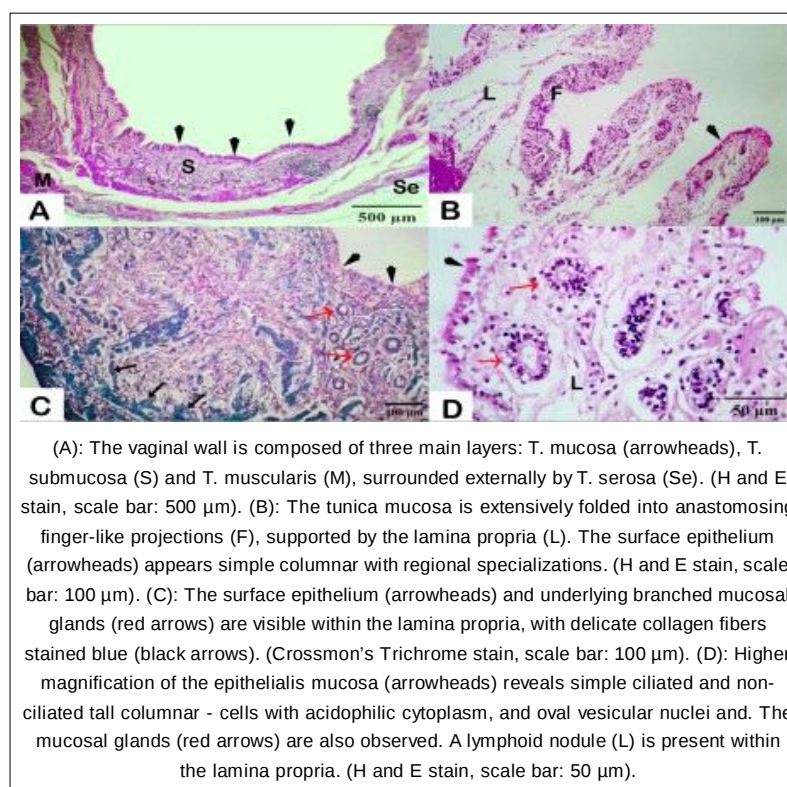

Fig 3: Photomicrographs of the infundibulum part of the oviduct of adult female *Columba oenas* showing.

Vagina

The vaginal mucosa featured longitudinal folds (Fig 7A) lined by simple/pseudostratified columnar epithelium (Fig 7B). Branched tubular glands opened into the lumen (Fig 7C) and showed strong AB-positivity with dark blue acidic mucin granules (Fig 7D). The muscularis was exceptionally thick.

According to the histological measurements (Table 2), the mean epithelial thickness of the vagina was $28.35 \pm 0.39 \mu\text{m}$, the submucosal layer thickness was $45.28 \pm 0.54 \mu\text{m}$ and the muscular layer thickness was $195.43 \pm 0.79 \mu\text{m}$, which was significantly the highest ($P < 0.05$) among all oviduct segments. The mean height of the mucosal folds was $380.45 \pm 0.84 \mu\text{m}$ and their width was $110.27 \pm 0.71 \mu\text{m}$.

The results of the current study showed that the female reproductive system in *Columba oenas* consists solely of the left ovary and oviduct, while the right side is regressed. This feature is consistent with the findings of King and McLelland (1984), who noted that most bird species possess only a functional left ovary and oviduct, except for some birds such as falcons, which may retain a partially developed right reproductive tract. In a rare case, Kinsky (1971) reported the presence of paired ovaries in the kiwi (*Apteryx*). The stockdove (*Columba oenas*) is widespread in western and northwestern Iraq (Salim *et al.*, 2012). The anatomical measurements in our study align with those of Al-Dokhiel (2011) on the domestic pigeon (*Columba livia*), particularly in terms of the relative order of lengths and

diameters of the oviductal segments, although absolute values differ due to species-specific variation. The study observed that the magnum is the longest segment of the oviduct (representing 48.7% of the total length), while the uterus has the largest diameter. This agrees with Carreiro *et al.* (2021), who also found such similarities in domestic pigeons. These differences are associated with different functions of adaptation from each segment's need to perform: the magnum for its secretory function (albumen) needs a large secretory surface, while the uterus needs to be able to accommodate the egg through shell formation (Chousalkar *et al.*, 2010; Abd El-Rahmana *et al.*, 2024; Al-Maliki *et al.*, 2025).

The ovary at time of ovulation was histologically characterized by follicles at different stages of development in the outer cortex, indicative of continuous and synchronous ovarian function. This fits in accordance with Johnson (2014), wherein the avian ovary was characterized by staged follicular growth. The presented results agree with Johnson (2014), who described a hierarchy of staged follicular growth by the avian ovary. The existence of primordial, primary and secondary and mature follicles simultaneously is an indication of the cyclic nature of pigeon ovarian activity. Onagbesan *et al.* (2009) have also reported that the follicular dynamics in birds enables egg production for continuous periods. A recent transcriptome study by Zhang *et al.* (2023) in domestic pigeons. Also, during the different developmental stages of the follicles, noticeable patterns of gene expression

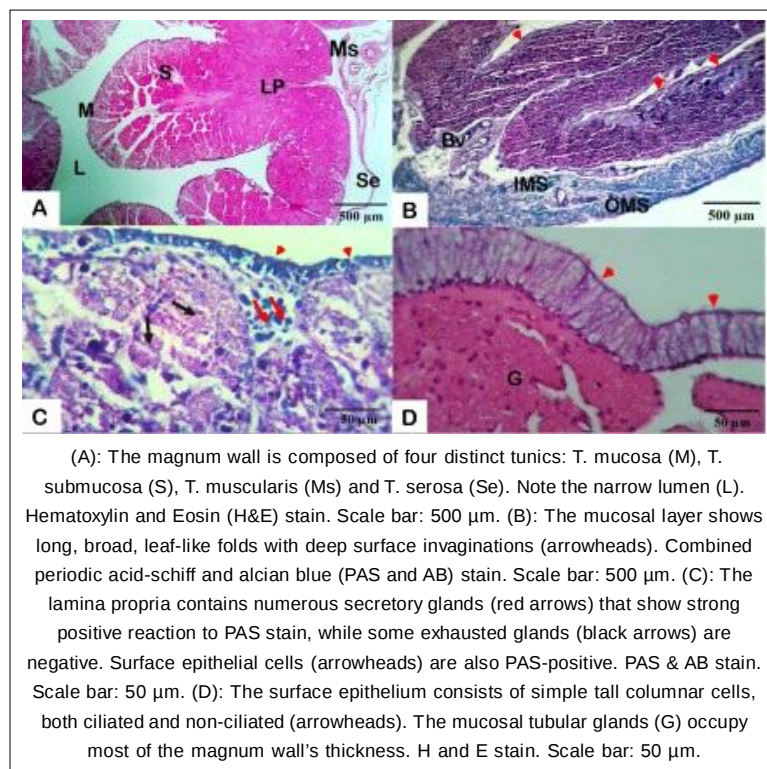

Fig 4: Photomicrographs of the magnum region of the adult female *Columba oenas* oviduct.

specific to follicular development stages were reported. Germinal vesicle and mature follicles displayed deposition vacuoles in the ooplasm yolk, like the findings of Rahman *et al.* (2019) in Japanese quail. The yolk nourishes the growing embryo. Stephens and Johnson (2019) emphasized the crucial role of egg yolk accumulation in determining egg quality and fertility.

The infundibulum featured branched finger-like mucosal folds composed of ciliated columnar epithelium. According to Bakst and Akuffo (2019) this structure is conducive to interception of the ovulated oocyte. Interestingly, lymphoid nodules were seen in the lamina propria, corroborating Madekurozwa (2016) who reported innate defense protection in the reproductive tract. The sperm storage tubules are also present in the infundibulum, as has been described by Martínez *et al.* (2017) that carry out sperm storage over weeks to fertilize multiple oocytes.

The magnum exhibited long, leaf-like mucosal folds and highly branched tubular glands in the lamina propria, which were consistent with those described by El-Sayed *et al.* (2021). Intense PAS-positive reactions were observed, which presumably indicate the secretion of glycoproteins involved in egg white formation) are responsible for the secretion of 40-50% of egg white proteins such as albumin, ovomucoid, lysozyme and other such, antimicrobial and antiviral proteins (Rahman and Sasanami, 2020). The longer magnum and its thick glandular organization might be because the major secretory function is developed,

because under this part, the egg is kept for 4-5 hr (Sasanami *et al.*, 2013; Razooki *et al.*, 2025; Jasim *et al.*, 2025).

The isthmus had wide mucosal folds and a stellate lumen lined by pseudostratified columnar epithelium and PAS-positive secretory glands. These characteristics are consistent with those of Hassan *et al.* (2019) and these generated isthmus compartments have been reported to include shell membrane-secreting cells in the epithelium of the isthmus (Razooki *et al.*, 2019). The glands are important to produce fibrous proteins that contribute to inner and outer shell membranes. As reported by Chousalkar *et al.* (2010), such membranes are composed of collagen, keratins and proteoglycans, which provide substrate for the calcium carbonate deposition. Our findings corroborate that the isthmus is involved in initial calcium salt deposition, as described by Chen *et al.* (2018); Mirhish and Nasif, (2013).

The uterus showed deep branched mucosal folds, ciliated columnar epithelium and branched tubular glands with strong PAS and Alcian blue staining. This histological pattern reveals the complex functioning of the uterus related to shell formation and agrees with Gómez *et al.* (2019). Uterine glands play a crucial role in the transport of calcium and carbonate ions necessary for the calcium carbonate shell, which represents 95% of the total shell weight. Reynolds *et al.* (2017) drew attention to the relationship between calcium metabolism and avian reproduction, where dietary sources and skeletal structures provide the necessary calcium. The uterus is another source of

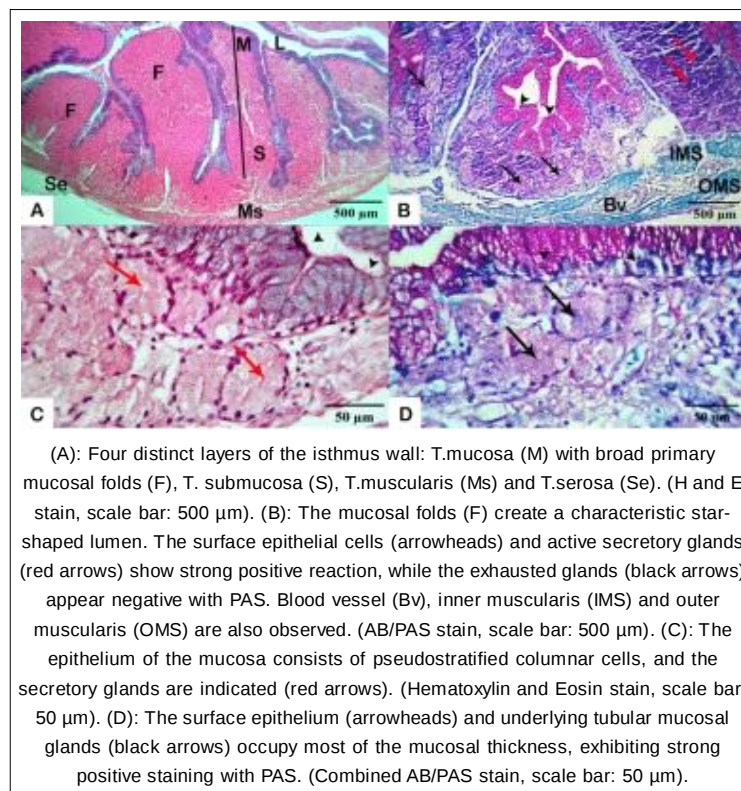

Fig 5: Photomicrographs of the isthmus part of the oviduct in adult female *Columba oenas* showing.

pigments to the shell, which may explain the presence of glands that produce both neutral and acidic mucins. The results correspond with those of Carreiro *et al.* (2021) and Ibrahim *et al.* (2015), who stressed the multifunctional role of uterine glands in pigeons.

The results of the study revealed deep longitudinal mucosal folds, a thick muscularis, particularly the longitudinal layer and branched glands positive to PAS and AB in the vagina. The longitudinal folds in the station increase the area and help with lubrication and the smooth passage of the egg. Analogous structures were described by Gómez *et al.* (2019), who emphasized their protective and secretory capacities. The thick muscular layer, especially the longitudinal muscle layer, allows forcing strong peristaltic contractions, which are essential for the expulsion of egg. Wang *et al.* (2014) reported the importance of the vaginal smooth muscles involving in the transportation of the egg from the ovary to the cloaca. Moreover, the vagina is involved in spermicide and immunity. The vaginal environment is known to serve as a selective barrier for healthy sperm before they get to the sperm storage tubules (Bakst and Akuffo, 2019). Positive PAS- and Alcian blue-stained glands indicate the production of mucus performing a role both mechanical and immunologic (Gómez *et al.*, 2019; Razooki *et al.*, 2020). The vagina also contributes to the immune system's selection of sperm as only healthy sperm through

mechanisms were described by Bakst and Akuffo (2019) can reach storage tubules of the infundibulum, this results in quality (Gupta and Bakst, 1993). The intense PAS and Alcian blue reactivity of the glands indicates that they secrete mixed mucins, as described by Gómez *et al.* (2019) who reported on its protective mechanical and immunological role in the process of egg laying.

Histological features were significantly different among oviductal segments in the present study (Table 2), which reflects the different functions of the segments in egg production. These results are consistent with Al-Mansour and Al-Zghoul (2020), who highlighted the relationship between the histological, physiological and biological function of the oviduct in the Eurasian collared dove. Epithelial thickness was greatest in the uterus ($45.31 \pm 0.53 \mu\text{m}$), followed by the magnum ($41.24 \pm 0.55 \mu\text{m}$), correlating with their secretory activity. Mucosal folds were longest in the uterus ($1760.4 \pm 0.41 \mu\text{m}$), increasing surface area for ion exchange during shell formation. (El-Sayed *et al.* 2021; Salam *et al.*, 2025; Abass *et al.*, 2025) linked fold length with secretory intensity. Gland diameter was largest in the magnum ($425.43 \pm 0.35 \mu\text{m}$), followed by the uterus ($360.77 \pm 0.75 \mu\text{m}$), consistent with their roles in secreting proteins and calcium, respectively.

Hassan *et al.* (2019) also described that hypertrophy of glandular cells observed in these segments is influenced by increased estrogen and progesterone at the time of

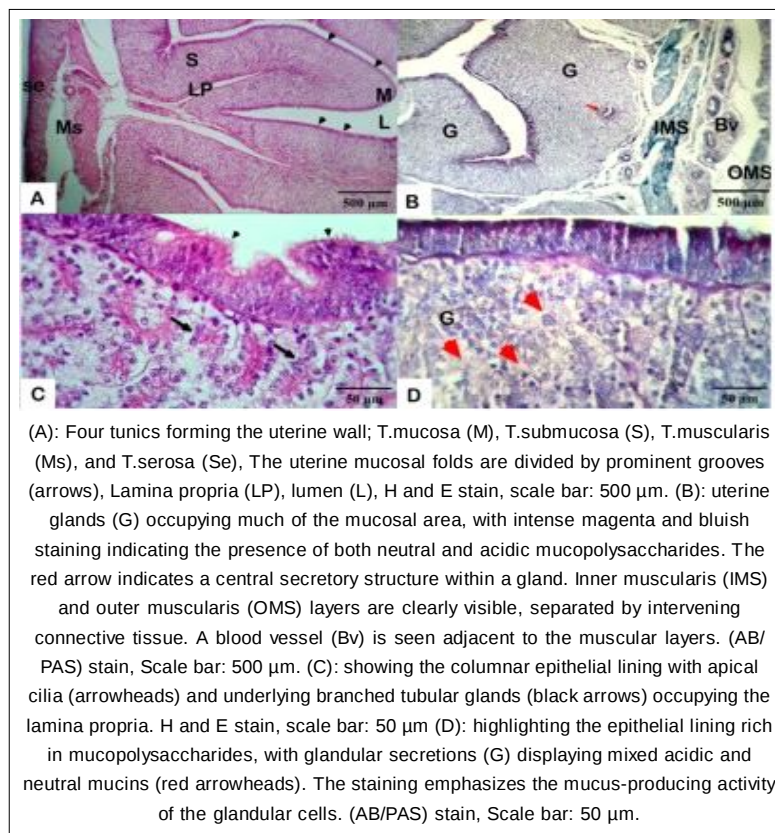

Fig 6: Photomicrographs of the uterus part of adult female *Columba oenas* oviduct showing.

egg-laying. The muscular layer was largest in the vagina and the uterus, the longitudinal muscle (455.8 ± 0.83 and 420.5 ± 0.59 μm , respectively), supporting the crucial role in egg transpor. Wang *et al.* (2014) have pointed out the requirement of powerful smooth muscles for egg-propulsion, especially after the completion of the shell.

Increased estrogen levels induce the development of the epithelial gland, progesterone is responsible for secretory activity and growth of the smooth muscle. Nakamura *et al.* (2021) highlighted the effect of progesterone on glandular development, notably in the magnum and uterus (Williams, 2012; van der Klein *et al.*, 2020). Prolactin is also involved in reproductive activities such as follicular development and glandular function (Hrabia *et al.* 2021) and further demonstrated by (Smith *et al.*, 2020; Ghiath *et al.*, 2025). The expansion and

increasing complexity of the gland during oviposition reflects hormonal response as described by Patel *et al.* (2010) who reported histological and biochemical ovarian alterations of domestic pigeons due to reproduction.

The female reproductive system in *Columba oenas*: Anatomical, histological and immunohistochemical study the anatomical and histological structures of the female reproductive system in *Columba oenas* were found to be like those in other birds, but with some species-specific character. The magnum accounts for a large amount in the oviduct length and then in domesticated chicken as observed by Nabil *et al.* (2022), indicating its functional specilization. The vaginal muscle layer in pigeons is thicker than that in quail, similar to that found in larger birds (Al-Dokhiel, 2011; Hmeed *et al.*, 2025; Al-Mashhadani *et al.*, 2024). Comparison with Al-Mansour and Al-Zghoul (2020)

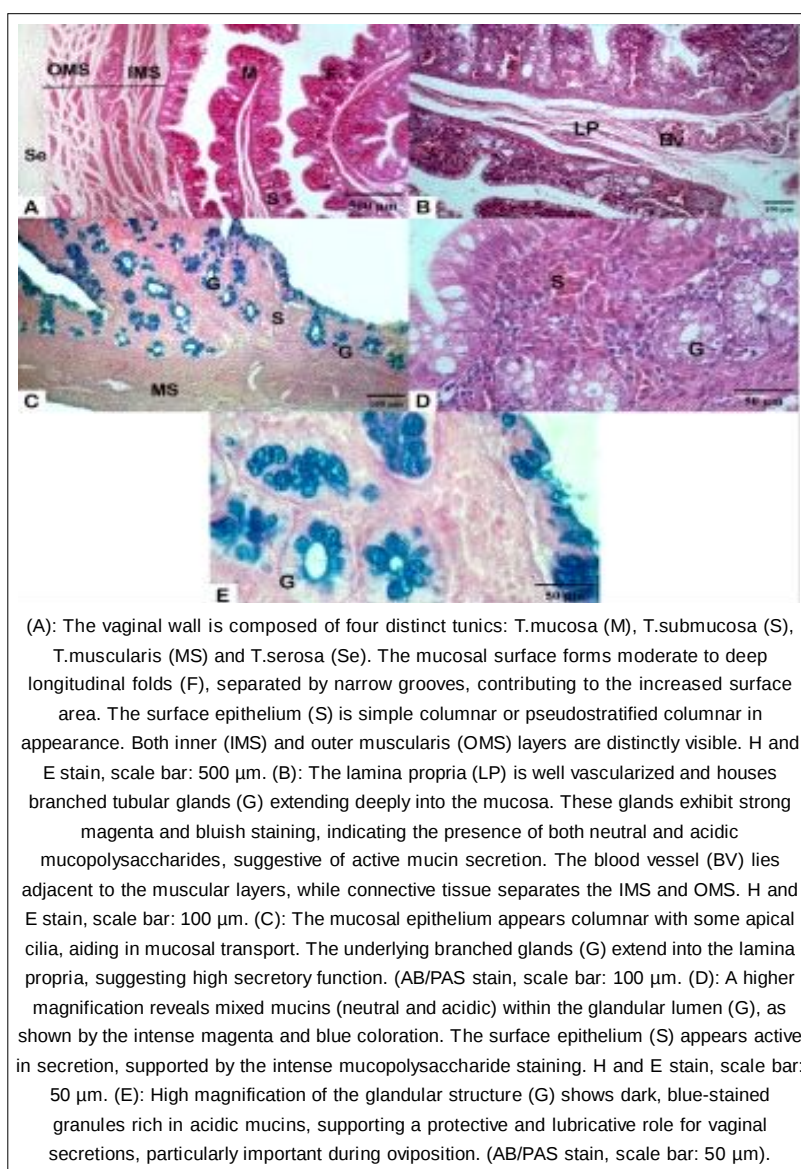

Fig 7: Photomicrographs of the vaginal part of adult female *Columba oenas* oviduct showing.

on the Eurasian collared dove revealed closely resembling structure of the oviduct with some differences in the size of mucosal folds and thickness of musculature, presumably attributable to phylogenetic distance. However, other research on phylogenetically more distant birds (e.g., Madekurozwa, 2016, on ostriches) show more pronounced structural dissimilarities, especially in sperm storage tubule layout and gland distribution, which suggest greater evolutionary divergent.

CONCLUSION AND RECOMMENDATION

1. The female reproductive tract of *Columba oenas* is clearly adapted for egg-laying and provides accounts of the histological structure that must ensure the specialized functions of each oviductal parts during the egg formation.
2. Histological examination demonstrated that there were significant differences of the type of epithelium, structure of mucosal folds, glands and muscle thickness between segments of the oviduct, which are conducive to their supporting crucial role in secretion, transport and calcification.
3. The study recommends comparative evaluation of the reproductive tract in different reproductive stages and correlating these changes with hormonal fluctuations (estrogen, progesterone, prolactin).
4. The use of advanced techniques such as electron microscopy, immunohistochemistry and 3D imaging is encouraged to explore microstructural and molecular mechanisms governing egg formation and reproductive function.

Novelty statement

Despite the extensive research on the reproductive systems of domestic avian species, there remains a notable scarcity of detailed anatomical and histological data regarding the female reproductive tract of wild pigeons, particularly the Stock Dove (*Columba oenas*) during the egg-laying period. To our knowledge, this is the first comprehensive study to document the gross morphology and microanatomy of the ovary and oviduct in *Columba oenas* in correlation with its reproductive cycle. This work provides novel insights into the segmental structure, glandular distribution, epithelial variations and functional specialization of the oviduct during peak reproductive activity. The findings contribute significantly to the comparative anatomy of wild columbids and offer a valuable baseline for future ecological, physiological and conservation-oriented studies.

Data availability statement

All data generated or analyzed during this study are included in the published article. Additional supporting materials are available from the corresponding author upon reasonable request.

Conflict of interest

The author warrants that there is no conflict of interest in the manuscript.

REFERENCES

- Abass, S.F., Hussein, M.S., Hasan, A.F., Al-Dulimi, A.G. and El-Wahsh, H.M. (2025). Effect of bee venom (*Apis mellifera*) on liver damage in mice with Ehrlich ascites carcinoma. *Regulatory Mechanisms in Biosystems*. **16(1)**: e25040-e25040.
- Abd El-Rahmana, H.A., Hasanb, A.F., Alyasiric, T., El-Wahshd, H.M., Althubyanie, S.A., Basyonyf, M.A. and Mahmodf, D.H. (2024). Co-treatment with cranberry and vitamin-c mitigates reproductive toxicities induced by phenobarbital in male rats. *Cell Physiol Biochem*. **58**: 722-738.
- Al-Dokhiel, A.H. (2011). Morphological and histological study of the ovary and oviduct in the pigeon (*Columba livia*). *Saudi Journal of Biological Sciences*. **18(3)**: 275-279. <https://doi.org/10.1016/j.sjbs.2011.01.007>.
- Al-Khuzayy, H.M., Al-Juraisy, Y.H., Hasan, A.F. and Tousson, E. (2024). Antitumor activity of β -glucan isolated from date fruits on cancer cells *in vivo*. *Opera Medica et Physiologica*. **11(3)**: 41-48.
- Al-Maliki, N.S., Jumaah, Y.H., Hameed, H.M., Khudhair, O.E., Hadid, M.A. and Hasan, A.F. (2025). Evaluation of miRNA-155 as a biomarker for cancer stem cells and its role in chemotherapy resistance in iraqi patients with acute myeloid leukemia. *Opera Medica et Physiologica*. **12(1)**: 30-37.
- Al-Mansour, M.I. and Al-Zghoul, M.B. (2020). Morphological and histological features of the ovary and oviduct in the Eurasian collared dove (*Streptopelia decaocto*) during the breeding season. *Veterinary Medicine International*. **2020**: 1-9. <https://doi.org/10.1155/2020/8857098>.
- Al-Mashhadani, T.A., Nafea, M.H., Obayes, K.R., Hussein, M.S. and Hasan, A.F. (2024). Biochemical effects of silver nanoparticles prepared by chemical reduction method on male rat kidney functions and antioxidant defense systems. *Agricultural Science Digest*. 1-7. doi: 10.18805/ag.DF-657.
- Altameemi, A.S., Kadhim, N.K. and Nsaif, G.S. (2021). Changes in interleukins and follicle stimulating hormone in toxoplasmosis male patients. *Indian Journal of Forensic Medicine and Toxicology*. **15(1)**: 803-807.
- Bakst, M.R. and Akuffo, V. (2019). Oviductal sperm storage in avian species. *Poultry Science*. **98(2)**: 805-812. <https://doi.org/10.3382/ps/pey443>.
- Carreiro, A.I., Fernandes, C.M. and Silva, P.M. (2021). Oviductal structure and ultrastructure of the domestic pigeon (*Columba livia*) during the reproductive cycle. *Animals*. **11(3)**: 723. <https://doi.org/10.3390/ani11030723>.
- Chen, W., Li, X. and Wang, H. (2018). Molecular mechanisms of eggshell biomineralization in birds. *Comparative Biochemistry and Physiology Part A: Molecular and Integrative Physiology*. **223**: 10-17. <https://doi.org/10.1016/j.cbpa.2018.05.003>.
- Chousalkar, K.K., Roberts, J.R. and Sexton, M. (2010). Eggshell quality: A mechanistic overview of main factors involved in the development of abnormalities. *World's Poultry Science Journal*. **66(4)**: 743-752. <https://doi.org/10.1017/S0043933910000714>.

- El-Sayed, A.A., Hassan, S.M. and Abdel-Rahman, H. (2021). Histomorphological changes in the ovary of the domestic pigeon (*Columba livia domestica*) during different reproductive stages. *Journal of Advanced Veterinary Research*. **11(2)**: 78-85.
- Ghiath, Y., Mtashar, B.A., AL-Zuhairy, N.A.H.S., Hussein, M.S. and Hasan, A.F. (2025). Interplaying correlation of some genetic and inflammatory factors among patients with polycythemia vera. *Asian Journal of Dairy and Food Research*. **44(5)**: 768-773. doi: 10.18805/ajdfr.DRF-492.
- Gómez, M.J., Ruiz, A. and Sánchez, L. (2019). Histochemical characterization of mucins in the avian oviduct. *Histochemistry and Cell Biology*. **152(5)**: 367-378. <https://doi.org/10.1007/s00418-019-01811-6>.
- Gupta, S.K. and Bakst, M.R. (1993). Turkey hen sperm storage tubules: A review. *Poultry Science*. **72(5)**: 923-928. <https://doi.org/10.3382/ps.0720923>.
- Hassan, S.M., Ali, A.K. and Mohamed, H.S. (2019). Histological and histochemical study of the oviduct in the laying hen (*Gallus gallus domesticus*). *Journal of Veterinary Anatomy*. **12(2)**: 1-16. <https://doi.org/10.21608/jva.2019.52115>.
- Hameed, H.M., Razooki, Z.H. and Hasan, A.F. (2025). Therapeutic effect of essential oils (*Citrus sinensis*) against ehrlich ascites model induced renal toxicity in female mice. *Agricultural Science Digest*. **45(2)**: 317-322. doi: 10.18805/ag.DF-632.
- Hmeed, E.Z., Mtashar, B.A., Ghiath, Y., Al-Alwany, S.H.M., Hussein, M.S. and Faraj, Y.F. (2025). Investigation of TYMS (rs 2853542) polymorphism and cytomegalovirus in patients with acute lymphoblastic leukemia. *Journal of Bioscience and Applied Research*. **11(1)**: 233-242.
- Hrabia, A., Sechman, A. and Rzaşa, J. (2021). Prolactin and its role in avian reproduction. *General and Comparative Endocrinology*. **311**: 113835. <https://doi.org/10.1016/j.ygcen.2021.113835>.
- Ibrahim, I.A., Ahmed, A.K., Mokhtar, D.M., Desoky, M.M.E. (2015). Gross and microanatomical studies on the uterus of Japanese quail (*Coturnix japonica*) during the post-hatching period with special emphasis on sperm host gland. *J. Vet. Sci. Technol*. **6(6)**: 272. <https://doi.org/10.4172/2157-7579.1000272>.
- Jasim, B.H., Mohammed, K.R., Mohammed, S.A., Sulaiman, S.D. and Hasan, A.F. (2025). Extraction, optimization and purification of anti-cancer L-glutaminase enzyme from bacillus subtilis B7.
- Johnson, A.L. (2014). The avian ovary and follicle development: Some comparative and practical insights. *Turkish Journal of Veterinary and Animal Sciences*. **38(6)**: 660-669. <https://doi.org/10.3906/vet-1405-42>.
- Kareem Kadhimi, N. and Hussein Zwamel, A. (2023). The GGC medium reduces the DNA fragmentation of human spermatozoa via in vitro activation. *Archives of Razi Institute*. **78(2)**: 709-714.
- Kim, J.H., Park, M.J. and Lee, S.H. (2016). Effects of photoperiod on the reproductive cycle of domestic pigeons. *Poultry Science*. **95(10)**: 2304-2311. <https://doi.org/10.3382/ps/pew160>.
- King, A.S. and McLelland, J. (1984). Birds: Their structure and function. *Baillière Tindall*. pp: 334.
- Kinsky, F.C. (1971). The consistent presence of paired ovaries in the Kiwi (Apteryx) with some discussion of this condition in other birds. *Journal of Ornithology*. **112(3)**: 334-357. <https://doi.org/10.1007/BF01640692>.
- M Obaid, R., Tareq Yaseen, F., Kareem Kadhimi, N., Hameed Salim, D., Tarq Sabar, Z., Sahib Abd, D. and Hasan, A.F. (2025). Changes in the level of lipid profile in diabetes mellitus in samples patients. *Journal of Bioscience and Applied Research*. **11(1)**: 331-336.
- Madekurozwa, M.C. (2016). Ultrastructural features of the sperm storage tubules in the oviduct of the ostrich (*Struthio camelus*). *Microscopy Research and Technique*. **79(6)**: 544-551. <https://doi.org/10.1002/jemt.22664>.
- Martínez, C.A., González, S. and Ramírez, P. (2017). Oviductal sperm-host interaction in Columba livia: A scanning electron microscopy study. *Microscopy and Microanalysis*. **23(4)**: 789-797. <https://doi.org/10.1017/S1431927617000528>.
- Mirhish, S.M., Nsaif, R.H. (2013). Histological study of the isthmus and uterus of turkey hens (*Meleagris gallopavo*). *Glob. J. Biosci. Biotechnol*. **2**: 337-340.
- Nabil, T.M., Hassan, R.M., Mahmoud, H.H., Tawfik, M.G. and Moawad, U.K. (2022). Histomorphology and histochemistry of the oviduct in laying Turkey hens with emphasis on the sperm host glands. *Adv. Anim. Vet. Sci*. **10(5)**: 1076-1089.
- Nakamura, K., Suzuki, H. and Yamamoto, Y. (2021). Role of progesterone in avian oviductal gland development. *Journal of Experimental Zoology*. **335(2)**: 123-135. <https://doi.org/10.1002/jez.2531>.
- Obaid, R.M., Yaseen, F.T. and Mukhlif, M.Y. (2020). Blood cells depletion after chemotherapy in Iraqi women with breast cancer. *Indian Journal of Forensic Medicine and Toxicology*. **14(4)**: 3379-3382.
- Obaid, R.M., Yaseen, F.T. and Salim, A.K. (2020). Correlation between vitamin D3 (cholecalciferol) and thyroid diseases in Iraqi patients. *Annals of Tropical Medicine and Public Health*. **23**: 231-603.
- Onagbesan, O., Metayer, S., Tona, K. and Williams, J. (2009). Ovarian follicular dynamics and oocyte maturation in birds. *Poultry Science*. **88(5)**: 1045-1054. <https://doi.org/10.3382/ps.2008-00394>.
- Patel, S.K., Desai, P. and Joshi, R. (2010). Histological and biochemical changes in the ovary of Columba livia during different reproductive phases. *Journal of Animal Physiology and Animal Nutrition*. **94(5)**: e129-e136. <https://doi.org/10.1111/j.1439-0396.2010.01001.x>.
- Rahman, M.A. and Sasanami, T. (2020). Egg formation in birds: An overview. *Journal of Poultry Science*. **57(1)**: 1-10. <https://doi.org/10.2141/jpsa.0190073>.
- Rahman, M.A., Islam, M.N. and Khan, M.F. (2019). Histological and ultrastructural study of the ovary in Japanese quail (*Coturnix japonica*). *Journal of Advanced Microscopy Research*. **14(3)**: 1-7. <https://doi.org/10.1166/jamr.2019.1578>.
- Razooki, Z.H., Abed, I.J. and Al-Mashhadani, M.K. (2019). Effect of the aqueous carbon source on growth rate of the microalgae *Coelastrella* sp. MH923012. *Plant Archives*. **19(2)**: 1420-1425.
- Razooki, Z.H., Al-Mashhadani, M.K. and Abed, I.J. (2020). Biomaterial composition of the microalga *Coelastrella* sp. (MH923012): Effect of carbon source. *Materials Today: Proceedings*. **20**: 621-626.

- Razooki, Z.H., Mohammed, S.A., Hameed, H.M., Hasan, A.F. and El-Wahsh, H.M. (2025). Prophylactic action of *Moringa oleifera* against cyclophosphamide-induced harmful effects in male mice. *J. Anim. Health Prod.* **13(2)**: 335-339.
- Reynolds, S.J., Perrins, C.M. and Brown, R.E. (2017). Calcium metabolism and reproductive ecology in birds: A review. *Avian Biology Research.* **10(3)**: 137-149. <https://doi.org/10.3184/175815617X14951978309697>.
- Salam Hussein, M., Falah Abass, S., Flayyih Hasan, A., G Al-Dulimi, A. and M El-Wahsh, H. (2025). Protective role of bee venom (*Apis mellifera*) against kidney damage in female mice with cancer. *Asian Pacific Journal of Cancer Prevention.* **26(6)**: 2233-2238.
- Salim, M.A., Al-Sheikhly, O.F., Majeed, K.A. and Porter, R.F. (2012). An annotated checklist of the birds of Iraq. *Sandgrouse.* **34(1)**: 3-44.
- Sasanami, T., Matsuzaki, M., Mizushima, S. and Hiyama, G. (2013). Egg envelope formation in birds. *Journal of Reproduction and Development.* **59(4)**: 334-338. <https://doi.org/10.1262/jrd.2013-038>.
- Sharaf, A., Eid, W., Abuel-Atta, A.A. (2013). Age-related morphology of the ostrich oviduct (isthmus, uterus and vagina). *Bulg. J. Vet. Med.* **16(3)**: 145-158.
- Smith, E.R., Johnson, D.L. and Brown, K.M. (2020). Impact of environmental stressors on the reproductive system of *Columba livia*. *Environmental Research.* **189**: 109934. <https://doi.org/10.1016/j.envres.2020.109934>.
- Stephens, M.L. and Johnson, P.A. (2019). Ovarian follicle development in birds: A comparative review. *Poultry Science.* **98(12)**: 6255-6263. <https://doi.org/10.3382/ps/pez522>.
- van der Klein, S.A.S., Bédécarrats, G.Y. and Romero, L.M. (2020). A review of interactions between hormones and ovarian dynamics in birds. *Frontiers in Physiology.* **11**: 572433. <https://doi.org/10.3389/fphys.2020.572433>.
- Vijayakumar, K., Paramasivan, S., Madhu, N. (2016). Histological and histochemical observations on oviduct of laying and non-laying emu birds (*Dromaius novaehollandiae*). *Int. J. Agricult. Sci. Res.* **6(4)**: 89-96.
- Wang, Q., Zhang, L. and Liu, Y. (2014). Hormonal regulation of oviductal contractility in birds. *General and Comparative Endocrinology.* **207**: 94-101. <https://doi.org/10.1016/j.ygcen.2014.06.023>.
- Williams, T.D. (2012). Physiological Adaptations for Breeding in Birds. Princeton University Press.
- Yahya, A., Adil Obaid, W., Mohammed Hameed, O. and Hasan, A.F. (2024). Histopathological and immunohistochemical studies on the effects of silver oxide nanoparticles (AgNPs) on male rats' liver. *Journal of Bioscience and Applied Research.* **10(3)**: 392-398.
- Yaseen, T.F., Al-Jumaily, K.M.R. (2025). The impact of interleukin-21 and 23 serum level and gene expression in celiac disease among sample of iraqi patients. *Asian Journal of Dairy and Food Research.* **44(2)**: 234-239. doi: 10.18805/ajdfr.DRF-476.
- Yaseen, F.T. and Al-Jumaily, R.M.K. (2024). Evaluation of global DNA methylation, homocysteine and vitamin B12 levels among patients with celiac disease. *Gastroenterology.* **58(4)**: 258-263.
- Zhang, Y., Li, W. and Chen, H. (2023). Transcriptomic analysis of ovarian follicles in *Columba livia* during egg formation. *Genomics.* **115(4)**: 110601. <https://doi.org/10.1016/j.ygeno.2023.110601>.